

Assessment of Incessant Intake of Levonorgestrel Oral Contraceptive and the Effect of Drug Withdrawal on Liver Function and Integrity

Catherine Adeniji, Ph.D.¹, Osasenaga Ighodaro, Ph.D.¹, Abiola Adeosun, Ph.D.¹,
Oluwadara Adeleke, B.Sc.¹, Ololade Kolaru, B.Sc.¹, Oluwatosin Saibu, M.Sc.²

¹Department of Chemical Sciences, Faculty of Natural and Applied Sciences, Lead City University, Ibadan, Oyo State 200255, Nigeria.

²Department of Chemistry and Biochemistry, New Mexico State University, Las Cruces 88003, USA.

Received 3 January 2025 • Revised 2 May 2025 • Accepted 24 May 2025 • Published online 29 October 2025

Abstract:

Objective: This study used female Wistar rats to evaluate the impact of incessant intake of levonorgestrel on liver function and integrity, and to observe the effect of drug withdrawal on the organs. (organ).

Material and Methods: Sixty rats (110–120g) were randomly placed in 3 groups (n=20). Group A was given the human dose equivalent of 1.83 mg/kg/bodyweight (BW) orally once weekly, Group B was given the same dose orally twice weekly, while Group C, serving as the control, was given the same dose of the vehicle solution. Rats were given food and water *ad libitum*. At the end of 30 days of treatment, 5 rats from each group were sacrificed by cervical dislocation, blood and the liver were harvested, weighed, and processed for biochemical and histological analyses. This was repeated at 60 and 90 days. The last batch of rats was left for another 30 days for possible recovery.

Results: The serum concentration of aspartate aminotransferase (AST), alanine aminotransferase (ALT), alkaline phosphatase (ALP), gamma-glutamyl transferase (γ GT), and total protein were significantly elevated in the serum. The histopathological examination showed hyperplastic degeneration and extensive tubular necrosis in the treated groups. After the drug was withdrawn, the altered levels of some of the determined biomarkers were not reversed.

Conclusion: This study showed a dose- and time-dependent toxicity of the liver, which was associated with levonorgestrel without improvement after drug withdrawal.

Keywords: contraceptives, hepatotoxicity, levonorgestrel, organ-toxicity

Contact: Catherine Adeniji, Ph.D.
Department of Chemical Sciences, Faculty of Natural and Applied Sciences,
Lead City University, Ibadan, Oyo State 200255, Nigeria.
E-mail: adeniji.catherine@lcu.edu.ng

J Health Sci Med Res
doi: 10.31584/jhsmr.20251275
www.jhsmr.org

© 2025 JHSMR. Hosted by Prince of Songkla University. All rights reserved.
This is an open access article under the CC BY-NC-ND license
(<http://www.jhsmr.org/index.php/jhsmr/about/editorialPolicies#openAccessPolicy>).

Introduction

The abuse and misuse of drugs is a serious public health concern worldwide and has become one of the biggest societal issues in several nations of the world¹. One of the drugs commonly misused among young adults is contraceptives, and this is because, more than ever before, there is an increase in unprotected sexual activities among youths, irrespective of their educational, religious, or socioeconomic background or exposure². Studies have ascertained that many females have knowledge of the existence of emergency contraceptives for use either before or after coitus, and that a large population uses the pills often³. Studies have also indicated that a good percentage of these young ladies do not possess adequate knowledge about the proper use of these medications, and they often take these contraceptives without a prescription as they can easily purchase them in pharmacies in sub-Saharan Africa⁵. Over-the-counter dispensation of contraceptives might be one of the reasons for misuse, abuse, and continual use after sex without any awareness of their possible toxic effects on the vital organs (toxicity). There is concern about the chronic, continual use of contraceptives, and we fear that it could result in chronic health issues later in life.

Levonorgestrel (LNG), an emergency contraceptive pill, is a progestin-only hormonal oral contraceptive that a female can take within 72 hours after unprotected sexual intercourse to prevent pregnancy⁶. It is not recommended as a regular family planning method because of its low concentration of active ingredients. It should be used only in cases of emergency, hence the name: emergency contraceptive. It is available commercially as a single dose of 1.5 mg taken once or 2 tablets of 0.75 mg taken 12 hours apart⁶. This drug prevents pregnancy by inhibiting the fertilization of an egg by sperm cells; it prevents sperm migration and function in the genital tract by thickening the cervical mucus, and prevents implantation by thinning the endometrium. Administration within 24 hours after

intercourse has been shown to have 95.0 % effectiveness, while 48 and 72 hours after intercourse produced 85.0 % and 58.0 % effectiveness, respectively. The contraceptive's efficacy decreases the longer the interval of use post-intercourse². It is available over-the-counter and can be obtained without a doctor's prescription in many pharmacies, chemist stores, drug stores, or other superstores⁷. Its accessibility has been noted to trigger continuous misuse among adults due to increased sexual activities; however, the toxicity associated with its unabating long-term usage was not taken into cognizance. What was designed for emergencies only (1.5 mg LNG) is now used frequently like a regular family planning method, which contains about 0.1 mg of LNG. Despite clear appeals for LNG's safety, there is limited knowledge about the harmful effects of taking it frequently and for extended periods⁸. Therefore, this study used Wistar rats as an experimental model to investigate the effect of the incessant use of LNG on the main metabolic organs, namely the liver and kidney, and to observe the outcome of drug withdrawal on the biomarkers assessed.

Material and Methods

Sixty female rats of the *Wistar* strain weighing 160 –170 g were purchased from the Physiology Department of the University of Ibadan. They arrived safely at the animal house of the Lead City University and were handled in compliance per the protocols established by the National Institutes of Health Guide for the Care and Use of Laboratory Animals in research (NIH publications No. 8523, revised 2011). They were fed with rat pellets and water *ad libitum*. The animals were acclimatized for 3 weeks before the commencement of the study. They were assigned to 3 groups (n=20). Groups A and B were administered levonorgestrel (1.83 mg/kg bodyweight (BW)) once and twice weekly, respectively, while group C was administered vehicle (normal saline). Administration in all groups was done via oral gavage. Five rats were sacrificed through

cervical dislocation from each group at the end of 30, 60, and 90 days. After the third batch of sacrifice at 90 days, the remaining 5 rats from each group were left untreated for an additional 30 days to monitor recovery. During each batch of sacrifice, blood and the liver were taken for processing and biochemical and histopathological analyses.

Blood was collected into non-heparinized bottles and centrifuged at 3000 revolutions per minute (rpm) for 15 minutes using a table centrifuge, and the serum was obtained. The liver was homogenized separately in a homogenizing buffer (ice-cold phosphate buffer, 0.1M, pH 7.4) to make a 2.0 % homogenate, using a Teflon homogenizer. The resulting homogenate was centrifuged at 10,000 g for 10 minutes in a Microfield refrigerated centrifuge (Model: MF – TGL16) at 4 °C to obtain the post-mitochondrial fraction.

Determination of Liver function biomarkers

Aspartate transaminases (AST), alanine aminotransferase (ALT), and alkaline phosphatase (ALP) activities were determined quantitatively in the serum with Randox kits from Randox Laboratories Limited, United Kingdom. Total protein in the serum was estimated using a standard procedure (Biuret method)⁹. Gamma-glutamyl transferase (γ GT) was determined using Spectrum kits produced by the Egyptian Company for Biotechnology, Cairo, Egypt.

Histopathological examination of organ

Sections of about 3 to 5 μ m of the liver were fixed in 10.0% phosphate-buffered formalin immediately after excision and used for histopathological analysis, which was done following the standard preparation and hematoxylin-eosin staining method described by Alam et al¹⁰.

Statistical Analyses of the Data

Data obtained were expressed as mean deviation (S.D.), n=5, using Graph Pad Prism version 9. Treated

and control groups were compared using row statistics and 2-way ANOVA (multiple comparison TUKEY test). Statistical significance was set at a 95.0% confidence level (p-value<0.05). α showed a statistical significance when, once weekly, it was compared with the control (p-value<0.05). β indicated a statistical significance when, once weekly, it was compared with those treated twice weekly (p-value<0.05). γ showed significance when, twice weekly, it was compared with the control (p-value < 0.05).

Results

The liver function biomarkers, namely AST, ALT, and ALP, were elevated in the serum of the rats given LNG (Figure 1A–C). AST concentration in the serum (Figure 1A) was elevated, and the increase occurred progressively with treatment days. The ALT concentrations measured (Figure 1B) became significantly elevated in the serum at 90 days, and the increase was not reversed post-treatment. The concentration of γ GT determined in this study was elevated significantly in the treated group when compared with the control (Figure 1D). The increase was promptly reduced during the post-treatment period. Twice weekly, there was a significant increase from the first month up until the treatment period. Total protein levels (Figure 1E) showed remarkable improvement in the post-treatment period, after a decrease of about 70.0 % at 90 days of twice-weekly treatment when compared with the control.

The histopathological examinations showed a great aberration of the liver, especially in the rats given LNG twice weekly, when compared with the control (Figure 2). Treatment once weekly (Figure 3) resulted in congestion and mild focal periportal and disseminated infiltration by inflammatory cells. In contrast, treatment twice weekly (Figure 4) caused marked disseminated congestion, mild disseminated periportal infiltration by inflammatory cells, and a lymphoid aggregate in zone 2 and the focal area of the hepatic nodules.

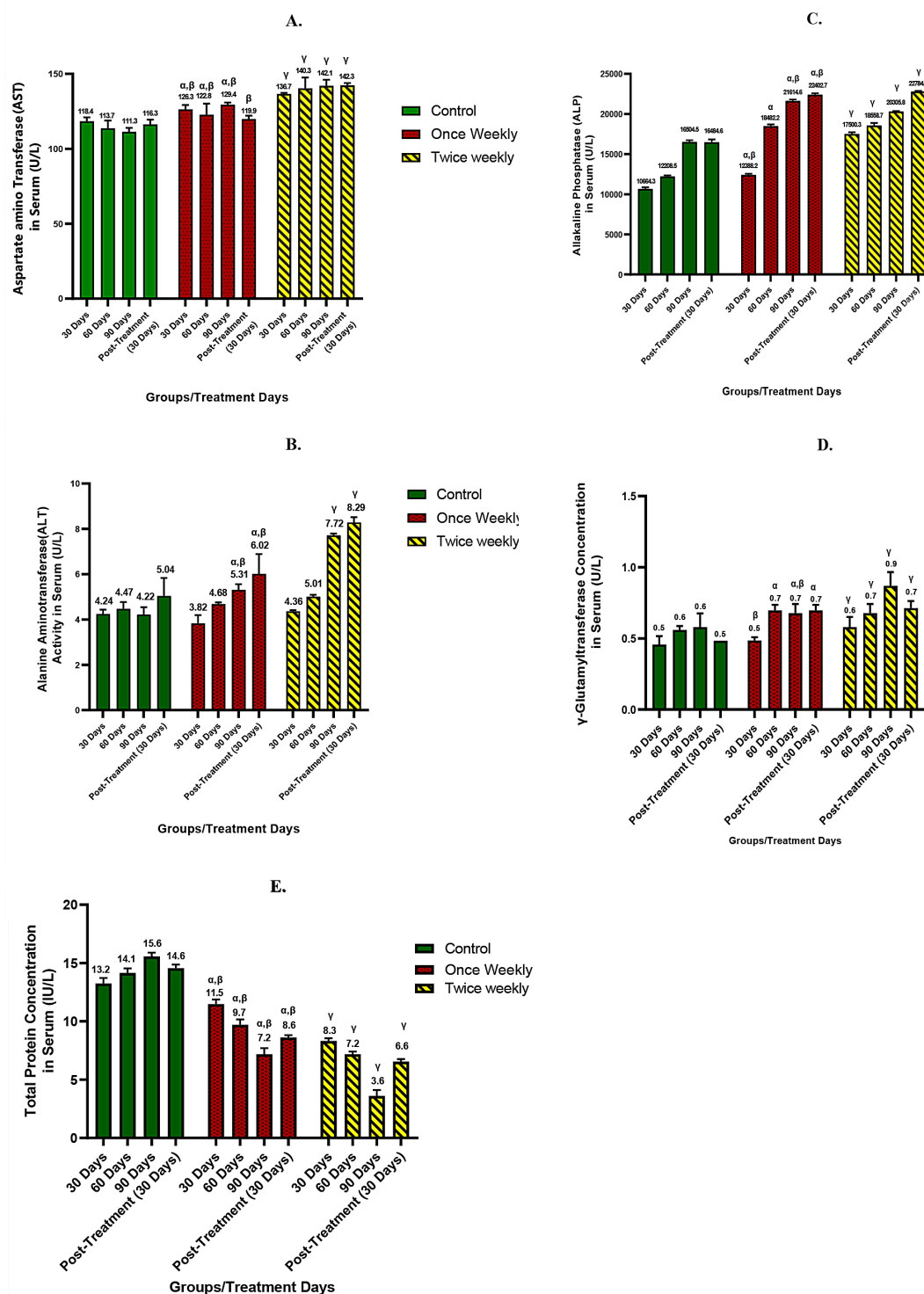

Figure 1 Concentrations of the liver function biomarkers (A – AST, B – ALT, C – ALP, D – γ GT, E – Total Protein) determined in the serum of rats administered with LNG once weekly and twice weekly compared with the control



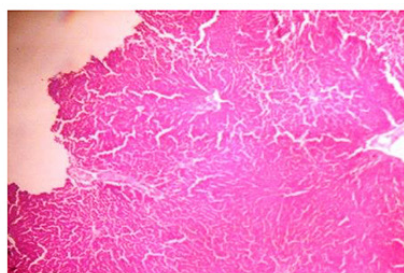

X40



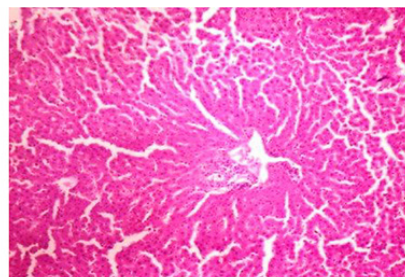

X100



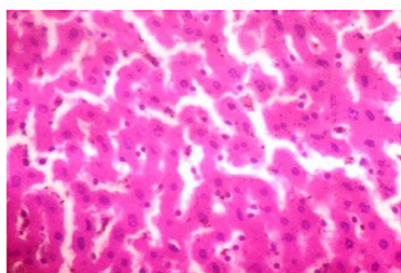

X400



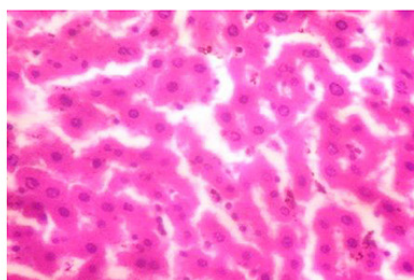

X400



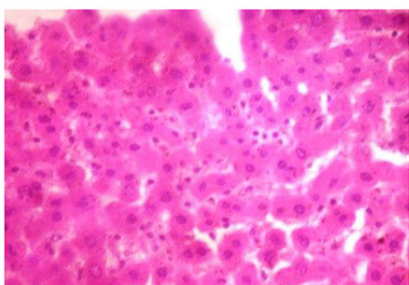

X400



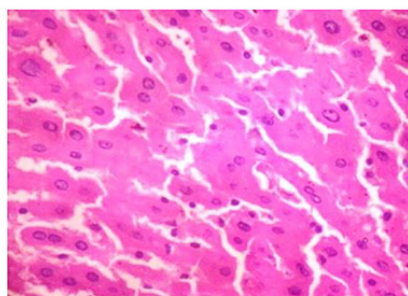

X400

Figure 2 Photomicrographs of the thin Sections of the liver tissues taken from the control group (plates show normal architecture of liver cells)

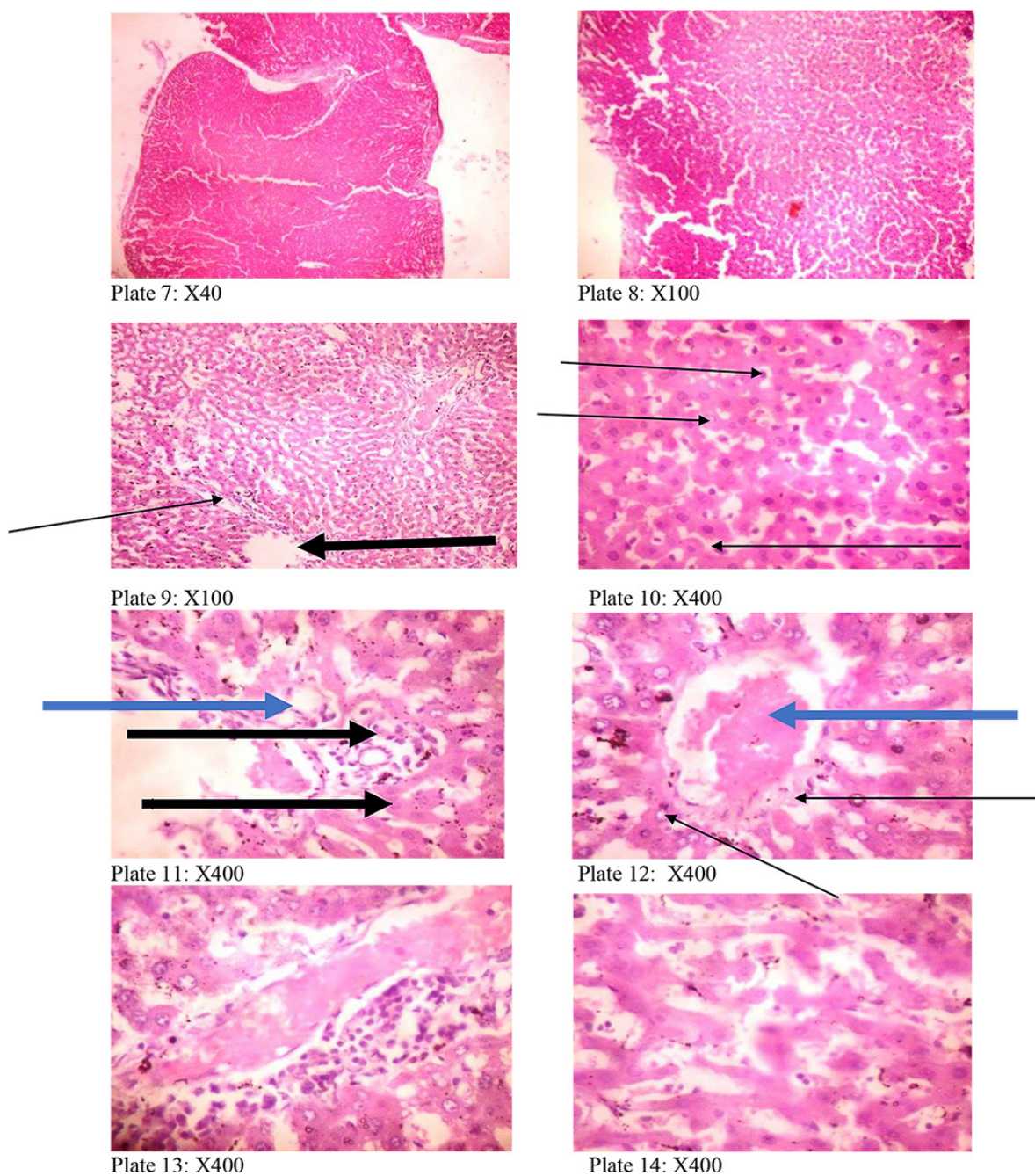

Figure 3 Photomicrographs of the thin sections of the liver tissues taken from the once weekly treated group (plates show infiltration of zone 2 by inflammatory cells (slender arrows, congestion (blue arrows), mild disseminated periportal infiltration by inflammatory cells (black arrows) and very mild disseminated infiltration of zone2 by inflammatory cells (slender arrows))

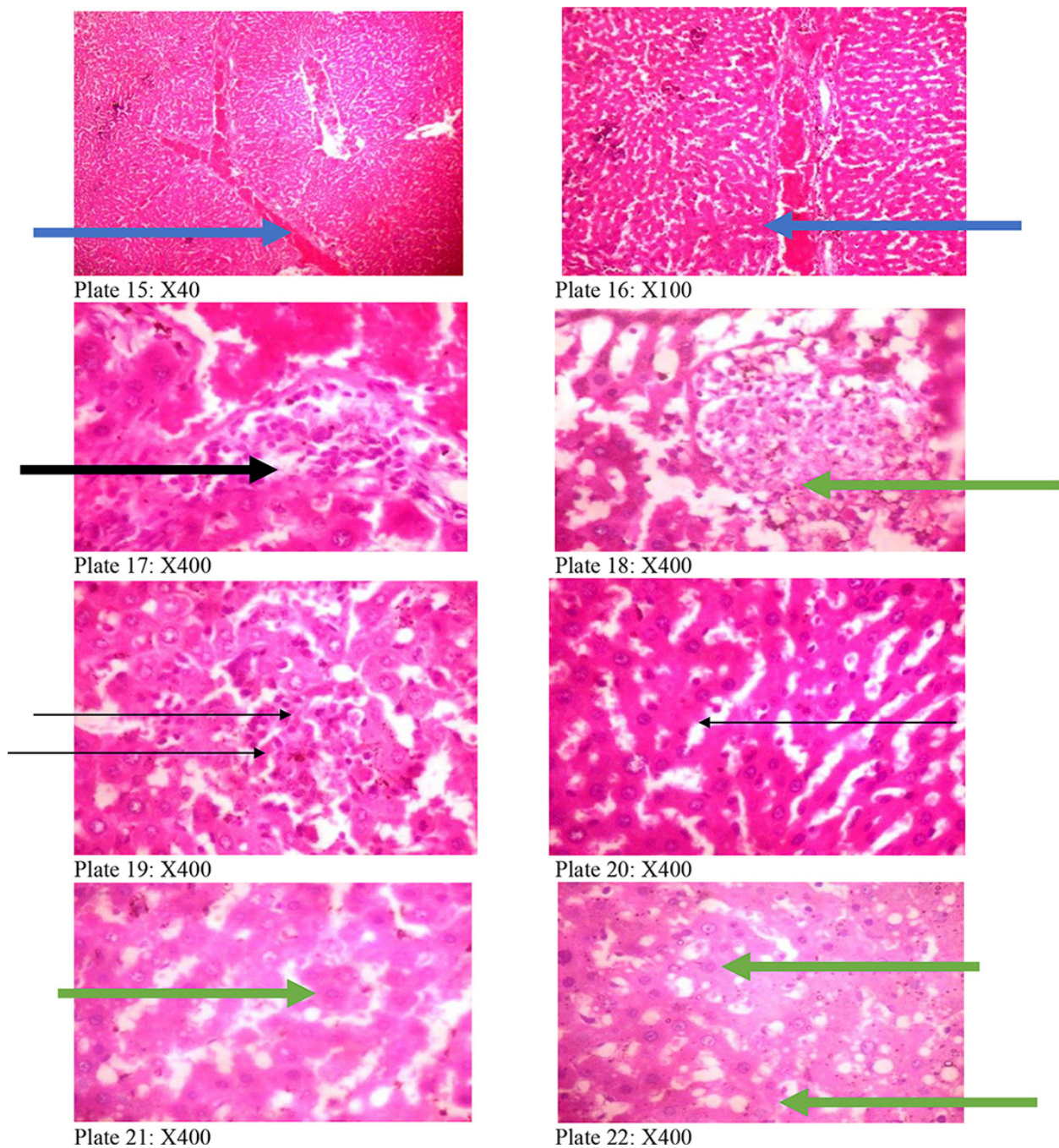

Figure 4 Photomicrographs of the thin sections of the liver tissues taken from the twice weekly treated group. There is marked disseminated congestion (blue arrows), mild disseminated periportal infiltration by inflammatory cells (black arrows), mild disseminated infiltration of zone 2 by inflammatory cells and lymphoid aggregate (slender arrows) and focal area of hepatic nodules (green arrow) mild disseminated infiltration of zone 2 by inflammatory cells (slender arrows), very mild periportal infiltration by inflammatory cells (black arrows) and disseminated microvesicular steatosis (green arrows)

Discussion

The high rise in the use of oral emergency contraceptive pills (ECPs) due to their effectiveness, accessibility, and affordability in a bid to prevent unwanted pregnancies and unsafe abortions is alarming. Several studies are clamoring for increased awareness and use of ECPs without much thought given to the effects of their continuous intake on the metabolic organs^{11,12}. The high prevalence of sexual activities has been contributed to by factors such as the early onset of puberty, peer pressure, exposure to pornographic movies, lack of communication between parents and teenagers, adverse opinions on premarital sexual abstinence, social media, a low level of sexual knowledge, late marriage, and increased sexual partner concurrency¹². The need to prevent unwanted pregnancies and unsafe abortions does not eradicate the fact that these drugs, like every other drug, are toxicants and must be biotransformed by the liver¹³.

The liver is a vital organ responsible for numerous metabolic, detoxification, and regulatory functions. The effect of liver injury could manifest as either impairment of liver functions, such as glucose metabolism, excretion of waste substances from the body in the bile, or synthesis of the important body proteins, such as albumin and coagulation factors, or impairment of blood circulation through the liver parenchyma cells. Distortion of the architectural configuration of the liver (lobule) leads to hindrance in blood flow and impairment in function, manifesting in poor glucose maintenance, impaired clearance of toxic wastes, ascites and pleural effusion, excessive bleeding, and escape of liver enzymes into the circulation¹⁴.

Certain liver enzymes such as AST, ALT, ALP, as well as γ GT, and total protein, are essential tools for assessing liver health, diagnosing liver disorders, and tracking disease progression and treatment efficacy¹⁵. Abnormalities in liver enzymes, notably aminotransferases, namely ALT and AST, can classify liver disorders into

cholestatic or hepatocellular patterns, and drugs can induce both types of damage. A disproportionate increase in the concentrations of the aminotransferases (Figures 1A and B), as observed in this study, in comparison with ALP (Figure 1C) and GGT (Figure 1D), is considered a hepatocellular pattern of abnormal liver function, which signifies a release of enzymes from the hepatocytes, resulting in elevated serum concentrations. The cholestatic pattern is associated with the elevation of ALP and total protein (albumin and bilirubin) levels¹⁶. This results from low specificity for liver diseases but high sensitivity, and γ GT is often used to clarify the origin of ALP elevation since γ GT elevation is also caused by biliary or hepatocyte disease¹⁷.

The abnormal liver function illustrated by the biological biomarkers determined in this research was further corroborated by the increase in relative liver weight and histological aberrations to the liver, which are also important indicators of organ integrity and function. These results are consistent with studies by Chane et al¹⁸ and Kowalska et al¹⁹, who also discovered that oral contraceptive users had higher concentrations of AST, ALT, ALP, and GGT than the control group; however, this conflicts with a study by Odinga et al²⁰, who claimed that intake of ECP did not significantly alter the concentrations of AST, ALT and ALP.

The damage caused to the metabolic organs by the intake of LNG may be as a result of any of the following: i. Interactions in the pathway of LNG; ii. Metabolism of LNG via reduction, hydroxylation, and conjugation (glucuronidation and sulfation); iii. Modulation of gonadal hormones. Firstly, if LNG interacts with drugs like barbiturates, phenytoin, and carbamazepine that can induce one of the cytochrome P450 liver enzymes, cytochrome P450 3A4 (CYP3A4), it is metabolized faster and lowers effectiveness. An increased rate of metabolism may be overwhelming on the liver, especially if it is a repeated exertion²¹. Secondly, levonorgestrel undergoes extensive reduction of the alpha, beta-unsaturated ketone in its ring

A. Levonorgestrel is metabolized in the liver by hydroxylation at carbons 2 and 16. The metabolites of both compounds circulate predominantly as sulfates and are found in the urine primarily in the glucuronide form. Conjugation of LNG occurs via glucuronidation and sulfation at the 17- β hydroxyl position to produce conjugates of glucuronides and sulfates, respectively, with glucuronide conjugates being more predominant (because the functional groups, namely phenol, alcohols, arylamines, and N-hydroxyl compounds, required for sulfation are less available). It is important to note that the metabolism of LNG in the liver produces metabolites such as sulfates and glucuronides. Although glucuronides are considered non-toxic, there are morphine-6-glucuronides that are toxic, but the pathway is not yet fully understood. Furthermore, the accumulation of morphine 3- and morphine-6-glucuronides has been reported with severe side effects²².

The modulation of gonadal hormones by the drug in a bid to prevent pregnancy and implantation may alter certain master regulators of reproduction, such as kisspeptins, which also participate in the control of metabolism and energy balance. After all, there is always a consequential relatedness between endocrine and metabolic diseases. The involvement of this hormone in metabolism may also explain the effect of LNG on body weight. Kisspeptin is encoded by kiss 1 and kiss 1R genes, which are expressed in metabolic tissues like the liver²². The modulatory effect of LNG on ovulation may cause a feedback stimulatory effect on kisspeptin, which is associated with metabolic dysfunction-associated fatty liver disease. Subsequently, kisspeptins and their receptor, KISS1R, have been noted to substantially influence the pathophysiology of many organs and to also modulate age-related diseases in these organs²³.

Since the severity of the effects of LNG on the liver occurs with the duration of use, this puts long-term users at a higher risk of liver damage²³. The harm caused to the liver by repeated drug intake becomes more pronounced

and debilitating, especially in susceptible individuals, owing to the genetic and environmental risk factors that are often undiagnosed or untreated. These risk factors alter hepatic metabolism and the excretion of therapeutic drugs, causing cellular stress, cell death, activation of an adaptive immune response, and the inability to adapt progresses to overt liver injury²⁴.

It has been reported that several prescribed and over-the-counter drugs have been implicated in drug-induced liver injury (DILI). Close monitoring when taking ECPs, especially with other drugs, and in situations of other underlying risks of liver diseases²⁵. Several drugs, such as alteplase, anicod, acenocoumarol, and antithrombin, were listed among several others that can increase the risk or severity of the adverse effects of LNG when taken in combination by modulating metabolism, bioavailability, and the therapeutic effects of LNG. Several users of ECPs are unaware of the health risks associated with the use of LNG in combination with other drugs, especially to the liver^{26,27}. This theory is in line with the findings of Sridharan et al²⁸, who suggested that several excipients in LNG, including silica colloidal anhydrous, cause harmful effects to the liver, such as inflammatory diseases and necrosis, and opposed to Connolly and Zuckerman's²⁹, who suggested that progestins are safe for use in patients with liver diseases. Drug withdrawal did not immediately reverse the effects of LNG on the liver's function and integrity.

Limitations of the Study

Animals were used in this toxicity study; therefore, it may not accurately capture and predict the outcome and adverse effects observable in humans.

Conclusion

Continuous LNG intake was toxic to the liver in a dose- and time-dependent manner, and there was no remarkable reversal with drug withdrawal. Animals that

were subjected to LNG twice weekly experienced greater assaults. This study, therefore, provides evidence that constant use of LNG as a regular form of contraception has the propensity to cause damage to the vital metabolic organs. There is a need to educate females on the difference between emergency contraceptives and other birth control pills safer for use in cases of continuous sexual activities.

Acknowledgment

The authors wish to acknowledge the help of the staff of the Biochemistry and Physiology Laboratories of Lead City University.

Conflicts of interest

None to declare.

References

1. Abishek R, Balamurugan J. An extensive study on drug abuse among medical and paramedical. *YMER* 2023;22:454–62
2. Salcedo J, Cleland K, Bartz D, Thompson I. Society of family planning clinical recommendation: emergency contraception. *Contraception* 2023;121:109958.
3. Sapapsap B, Leelakanok N, Boonpatharatthiti K, Siritientong T, Methaneethorn JA. Systematic review and meta-analysis of the prevalence and association between levonorgestrel and ectopic pregnancy. *Expert Opin Drug Saf* 2023;22:929–41.
4. Adigun MS, Fasogbon SA, Ajileye AB, Arije BS. Histo-toxic effects of the drug postinor-2 on the liver of female wistar rats. *Eur J Biomed Pharm Sci* 2016;3:528–30.
5. Mazer-Amirshahi M, Ye P. Emergency contraception in the emergency department. *Am J Emerg Med* 2023;63:102–5.
6. Leon-Larios F, Ruiz-Ferron C, Jalon-Neira R, Praena-Fernández J. Nursing students' knowledge, awareness, and experiences of emergency contraception pills' use. *J Clin Med* 2022;11:418–22.
7. Cleland K, Marcantonio TL, Hunt ME, Jozkowski KN. "It prevents a fertilized egg from attaching, and causes a miscarriage of the baby": a qualitative assessment of how people understand the mechanism of action of emergency contraceptive pills. *Contraception* 2021;103:408–13.
8. Leelakanok N, Methaneethorn JA. Systematic review and meta-analysis of the adverse effects of levonorgestrel emergency oral contraceptive. *Clin Drug Investig* 2020;40:395–420.
9. Alam MI, Ian W. The Haematoxylin and Eosin. In *Theory and Practice of Histology Techniques*, Whitehall Books Limited, Wellington, New Zealand 1996;121–9.
10. Gornall AG, Bardawill CJ, David MM. Determination of serum proteins by means of the biuret reaction. *J Biol Chem* 1949;177:751–66.
11. Crawford EE, Atchison CJ, Ajayi YP, AM Doyle. Modern contraceptive use among unmarried girls aged 15–19 years in south western Nigeria: results from a cross-sectional baseline survey for the adolescent 360 (a360) impact evaluation. *Reprod Health* 2021;18:01056–w.
12. Ferede TA, Muluneh AG, Wagnaw A. A prevalence and associated factors of early sexual initiation among youth female in sub-saharan africa: a multilevel analysis of recent demographic and health surveys. *BMC Women's Health* 2023;23:147–54.
13. Benhaddou AI, Bellifa N, Achouri MY. Drug addiction profile and monitoring liver functions tests of addicts at a specialized psychiatric treatment center. *J Surg Med* 2021;5:55–60.
14. Sumadewi KT. Embryology, anatomy and physiology of the Liver. *Indian J Clin Anat Physiol* 2023;10:138–44.
15. Sharma P. Value of liver function tests in cirrhosis. *J Clin Exp Hepatol* 2022;12:948–64.
16. Lala V, Zubair M, Minter DA. Liver Function Tests. In: *StatPearls* [homepage on the Internet] Treasure Island (FL): StatPearls Publishing; 2024. [cited 2024 Aug 15]. Available from: <https://www.ncbi.nlm.nih.gov/books/NBK482489>
17. M Ammar Kalas, Luis Chavez, Monica Leon, Pahnwat Tonya Taweeseedt, and Salim Surani. Abnormal liver enzymes: a review for clinicians. *World J Hepatol* 2021;13:1688–98.
18. Chane E, Wondifraw H, Hadgu R, Fasil A. Assessment of liver function tests of women taking hormonal contraceptives at university of gondar comprehensive specialized hospital and family guidance association of gondar, 2022; a comparative cross-sectional study. *PLoS ONE* 2023;18:e0289746.
19. Kowalska K, Ściskalska M, Bizoń A, Śliwińska-Mosson M, Milnerowicz H. Influence of oral contraceptives on lipid profile

- and paraoxonase and commonly hepatic enzymes activities. *J Clin Lab Anal* 2018;32:e22194.
20. Odinga TB, Lemii BC, Daka RI, Enebeli SK. Assessment on the effect of selected oral contraceptives on the liver functionality and integrity. *World J Bio Pharm Health Sci* 2022;09:046–54.
21. Stanczyk FZ, Roy S. Metabolism of levonorgestrel, norethindrone, and structurally related contraceptive steroids. *Contraception* 1990;42:67–96.
22. PubChem [home page on the Internet]. Bethesda (MD): National Library of Medicine (US), National Center for Biotechnology Information; 2004–. PubChem Compound Summary for CID 13109, Levonorgestrel; 2024 [cited 2025 Aug 8]. Available from: <https://pubchem.ncbi.nlm.nih.gov/compound/Levonorgestrel>
23. Brabaharan S, Veettil SK, Kaiser JE. Association of hormonal contraceptive use with adverse health outcomes: an umbrella review of meta-analyses of randomized clinical trials and cohort studies. *JAMA Netw Open* 2022;5:e2143730.
24. Andrade RJ, Chalasani N, Björnsson ES, Suzuki A, Kullak-Ublick GA, Watkins PB, et al. Drug-induced Liver Injury. *Nat Rev Dis Primers* 2019;5:58.
25. Kumar N, Surani S, Udeani G, Mathew S, John S, Sajan S, Mishra J. Drug-induced liver injury and prospect of cytokine-based therapy; a focus on il-2 based therapies. *Life Sci* 2021;278:119544.
26. Wishart DS, Feunang YD, Guo AC, Lo EJ, Marcu A, Grant JR, et al. DrugBank 5.0: a major update to the drugbank database for 2018. *Nucleic Acids Res Nucleic Acids Res* 2018;46:D1074–82.
27. Oddie PD, Heskin J, Leung S, Naous N, Garvey L, Cohen CE. Drug-induced liver injury secondary to increased levonorgestrel exposure in a patient taking ritonavir. *Int J STD AIDS* 2023;09564624231185889.
28. Sridharan K, Hasan HM, Al Jufairi M, Al Daylami A, Al Ansari E, Qader AM, Pasha SAA. Possible effects of excipients used in the parenteral drugs administered in critically ill adults, children, and neonates. *Expert Opin Drug Saf* 2020;19:1625–40.
29. Connolly TJ, Zuckerman AL. Contraception in the patient with liver disease. *Semin Perinatol* 1998;22:178–82.